Experimental lamellar corneal graft in dogs using preserved equine pericardium

Ceratoplastia lamelar experimental em cães com pericárdio de equino conservado

CORRESPONDENCE TO: Paulo Sérgio de Moraes Barros Departamento de Cirurgia Faculdade de Medicina Veterinária e Zootecnia da USP Cidade Universitária Armando de Salles Oliveira Av. Orlando Marques de Paiva, 87. 05508-000 - São Paulo - SP e-mail: pauloeye@usp.br

1-Departamento de Cirurgia da Faculdade de Medicina Veterinária e Zootecnia da USP-SP 2-Departamento de Anatomia Patalógica da Escola Paulista de Medicina da UNIFESP-SP

Paulo Sergio de Moraes BARROS1; Angélica Mendonça de Vaz SAFATLE1; Moacyr RIGUEIRO2

SUMMARY

The purpose of this paper was to study the preserved equine pericardium as a corneal lamellar graft of the dog. We performed in twelve adults, male and female mongrel dogs a superficial keratotomy 5 mm square and a fragment of equine pericardium of the same shape was sutured in place with multiple 7-0 nylon simple interrupted sutures. Each five animals were sacrificed in days 7, 15, 30 and 100 after surgery. The clinical and histological exams permitted us to assert that this membrane is a useful tissue to be used as a corneal lamellar graft of the dog.

UNITERMS: Cornea: Grafts: Pericardium.

INTRODUCTION

he superficial corneal lesions are a frequent problem presented to the veterinary ophthalmologists. One can have corneal tissue loss due to microorganisms or inflammatory cells destructive activities or by an iatrogenic way during neoplasia removals.

The cornea can be repaired by several means using synthetic or biological materials and his history comes from the end of the eighteenth century.

In medicine the lamellar autogenous or homologous grafts experienced a spectacular increasing in the past 30 years due to the development of the microsurgery, and corneal preservation, although in veterinary ophthalmology its use are not yet well established.

In veterinary ophthalmology the repair of the non fullthickness lesions of the cornea can be done using the third eyelid flap, conjunctiva peddle graft or conjunctival patch graft. Other procedures are widely used as tarsorrhaphy, corneoscleral transposition, tissue adhesives, contact lenses, and synthetic grafts.

The preserved biological membranes are used in medicine and in veterinary general surgery. Previous papers showed that homologous and xenologous pericardium, peritoneum, amniotic membrane, renal capsule preserved in glycerol are useful in the repair of superficial or full-thickness lesions of the cornea^{4,7,10}. Recently the amniotic membrane was used as an alternative substrate to treating persistent epithelial defects in human beings¹². The purpose of this paper was to study the clinical and histological aspects of the experimental use of preserved equine pericardium in the repair of superficial defects of the cornea of the dog.

MATERIAL AND METHOD

The use of the animals was according to the ARVO Resolution concerning the use of animals in research. Twelve adult male and female mongrel dogs with normal eyes weighing about 10 kg were divided into 4 groups of 3 animals.

A lamellar, 5 mm square corneal defect was created 2 mm from the limbus at the 11 o'clock position using a #11 scalpel blade. A 5 mm square piece of equine pericardium, and stored in 98% glycerin, was dehydrated in saline solution and sutured in the corneal defect in a single interrupted pattern using 7-0 nylon sutures (Fig. 1).

Gentamicin eyedrops were used every 6 hours for 15

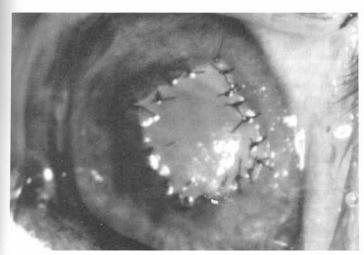

Figure 2

The same eye at day 100 showing the implant site with partial clearing of the implant.

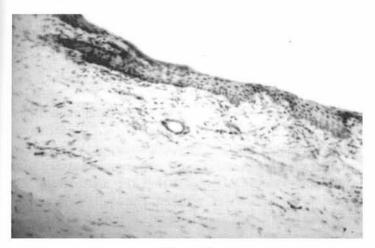

Figure 3
At day 100 are noted new vessels, fibrosis, mild chronic inflammatory process and epithelization at the implantation site (HE-100x).

days after surgery. The eyes were examined daily by slit lamp biomicroscopy, tonometry, and direct ophthalmoscopy. Blepharospasm, corneal edema, corneal vascularization, and other signs of graft rejection were evaluated. The dogs from each group was sacrificed at days 7, 15, 30 and 100 after surgery, and the eyes enucleated, fixed in 10% buffered formalin, and embedded in paraffin. Sections were stained with hematoxylin-eosin, and examined by light microscopy.

RESULTS

Using an experimental lamellar graft of preserved equine pericardium to repair corneal defects of the dog we could see that the corneas were transparent during all experiment (100 days). The graft was totally opaque at the

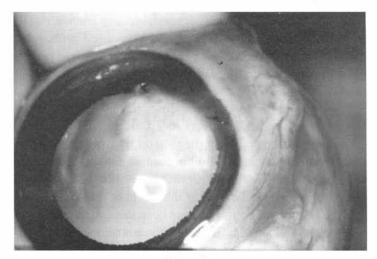

Figure 1

The eye of one dog just after the surgery showing the lamellar graft of equine pericardium.

beginning, and at day 30 one had less pacification, and at day 100 the graft was reasonable transparent (Fig. 2). The animals presented a mild blefarospasm until 15 days after surgery and quemosis for a week. The conjunctival congestion was intense at the beginning, slight at the day 30 and a normal conjunctiva could be observed at the end of the experiment.

New vessels were present at about day 10 and grew during the next 30 days towards the graft but at day 100 there were no more vessels. There were no significant signs in the anterior or posterior segments of the eye. Histologically we could see at the implant site a mild inflammatory cellular infiltrate at day 7. At day 100 one could see vessels, fibrosis, mild chronic inflammatory infiltrate, and a total epithelization of the cornea (Fig. 3) was observed. The anatomical and physiological aspects of the cornea were reestablished.

DISCUSSION

The repair of partial thickness of the cornea has been made by several procedures with the purpose of restoring the architecture of the corneal tissues and preventing the leakage of the intraocular contents.

Blogg; Stanley⁵ had repaired defects of the cornea and sclera after limbal melanoma removal using the cartilage and conjunctiva of the third eyelid; although with good results this technique seems to be mutilating.

Conjunctival flaps have been widely used to cover completely or partially the cornea, they provide protection, direct blood supply which transport of antimicrobial and anticollagenolytic agents to the corneal defects^{8,14,18,19}.

Tissue adhesives as methylmethacrylate have been used since 1968 in the treatment of corneal ulceration and perforation. The cyanoacrylate has a lower toxicity and is indicated to treat very small corneal punctures and with well-defined margins¹⁶. The Biofill had been used with good results¹⁷. Laus *et al.*¹¹ in an experimental study had used a gel-adhesive mixture (Colagel) in corneal lesions with poor results.

Hydrophilic soft contact lenses have been used in the treatment of superficial ulcers, deep ulcers, and refractory epithelial erosions⁹. The corneoscleral transposition covers the corneal defects by sliding corneal and scleral tissue adjacent to the defect¹⁵. This procedure has a disadvantage, as it causes an opacification at that point of the cornea.

The corneal grafts have not been used so frequently in veterinary ophthalmology although the autogenous techniques had an increase once these procedures are immunologically well accepted^{6,13}. The homologous graft frequently used in medicine has a restrict use in veterinary ophthalmology but the development of the methods of preservation of cornea for long periods²¹ and new microsurgical techniques will increase the use of the lamellar or penetrating keratoplasties.

The aim of these methods is to keep the integrity of the cornea by covering the cornea except the use of cartilage and conjunctiva of the third eyelid and the lamellar and penetrating keratoplasties that promote the substitution of the portion of the diseased cornea.

The opacification at the site of the graft is observed in almost methods of corneal lamellar repair but can be absent when treated by third eyelid flap, contact lens and temporary tarsorrhaphy. The lamellar graft of equine pericardium was opacified during almost all the experiment but at 100 day one could see a slight clear cornea and this is better when compared to the results of the treatment using the corneoscleral transposition¹⁵ and the cartilage and conjunctiva of the third

eyelid⁵ where a dense scar is observed. This opacification is not of importance when it is located at the periphery and there is no visual deficit.

The vascularization of the cornea had begun at day 10, which is coincident with the observation of Wilkie; Wolf²⁰, who used a synthetic tissue in a penetrating keratoplasty. The same occurred when other biological membranes were used^{1,2,3,7}. At day 30 the fluorescein dye test was negative once the epithelium had been restored with total epithelization of the graft.

A granulation tissue appeared with the new vessels and at about the day 20 it was plentiful. When Wilkie; Wolf²⁰ used a synthetic tissue as a graft the granulation tissue elevated the graft and at the fifth week of implantation the graft was totally covered by the granulation, and the graft had been removed. When the pericardium was used one could not observe this elevation, and the graft was kept in site once it was integrated to the recipient cornea.

Miosis and low intraocular pression were present in a few days after surgery probably due to a mild uveitis. The same occurred when other membranes were used in penetrating keratoplasties^{3,4}. It was not necessary any treatment to normalize this clinical signs.

At the histological exam one could see an inflammatory cellular infiltrate during all experiment, and at day 100 fibrosis and mild chronic inflammatory infiltrate could be seen. The epithelization began at day 7 and was complete at day 30.

These findings suggest that the anatomical and physiological aspects were restored. The equine pericardium preserved in glycerol would provide a helpful tissue to be used to repair superficial defects of the cornea of the dog and probably other species.

RESUMO

Com o objetivo de se estudar o comportamento, do ponto de vista clínico e histológico, do pericárdio de equino conservado em glicerina, nas reparações lamelares experimentais da córnea, foram constituídos 4 grupos com 5 cães cada. Após ceratectomia superficial de 5 mm x 5 mm um fragmento de igual tamanho de pericárdio de equino conservado em glicerina foi suturado usando-se fio monofilamentar de náilon nº 7-0 em pontos simples separados. Os animais foram sacrificados aos 7, 15, 30 e 100 dias de pós-operatório. Os resultados, tanto clínico quanto histopatológico obtidos, nos permitiram afirmar que o pericárdio de equino conservado em glicerina constituiu-se em boa alternativa de enxertia nos reparos lamelares da córnea de cães.

UNITERMOS: Córnea; Enxertos; Pericárdio.

REFERENCES

- 1- ANDRADE, A.L. Emprego experimental da cápsula renal de eqüino (Equus caballus, Linnaeus, 1758), conservada em glicerina, no reparo de ceratectomias superficiais em cães (Canis familiaris, Linnaeus, 1758). Avaliação clínica e morfológica. Jaboticabal, 1996. Dissertação (Mestrado) Faculdade de Ciências Agrárias e Veterinárias, Universidade Estadual Paulista "Júlio de Mesquita Filho".
- 2- BARROS, P.S.M.; GARCIA, J.A.; LAUS, J.L.; FERREIRA, A.; SALLES GOMES, T.L. Preserved equine amniotic membrane used in the repair of the cornea of the dog. Investigative Ophthalmology and Visual Science, v.36, n.4, p.S982, 1995.
- 3- BARROS, P.S.M.; SAFATLE, A.M.V.; RIGUEIRO, M. Uso do pericárdio de equino conservado em glicerina como enxerto penetrante da córnea de cães. Estudo experimental. Brazilian Journal of Veterinary Research and Animal Science, v.34, n.3, p.138-41, 1997.
- 4- BARROS, P.S.M.; SAFATLE, A.M.V.; MALERBA, T.A.; BURNIER Jr., M. The surgical repair of the cornea of the dog using pericardium as a keratoprosthesis. Brazilian Journal of Veterinary Research and Animal Science, v.32, n.4, p.251-5, 1995.
- 5- BLOGG, R.; DUTTON, A.G.; STANLEY, R.G. Use of third eyelid grafts to repair full-thickness defects in the cornea and sclera. Journal of American Animal Hospital Association, v.25, n.5, p.505-12, 1989.
- 6- BRIGHTMAN, A.H.; McLAUGHLIN, S.A.; BROGDON, J.D. Autologous lamellar corneal grafting in dogs. Journal of the American Veterinary Medical Association, v.195, n.4, p.469-75, 1989.
- 7- GARCIA, J.A.; BARROS, P.S.M.; LAUS, J.L.; FERREIRA, A.L. Implante de peritônio homólogo conservado após ceratectomia lamelar em cães. Brazilian Journal of Veterinary Research and Animal Science, v.33, p.290-4, 1996. Supplement 1.
- 8- HAKANSON, N.E.; MERIDETH, R.E. Conjunctival pedicle grafting in the treatment of ulcers in dog and cat. Journal of American Animal Hospital Association, v.23, n.6, p.641-8, 1987.
- 9- HERMANN, K. Therapeutic use of hydrophilic contact lenses. In: KIRK, R.W.; BONAGURA, J.D. ed. Current Veterinary Therapy X Small Animal Practice. Philadelphia: W.B. Saunders, 1989. p.640-1.
- KIM, J.C.; TSENG, S.C.G. Transplantation of preserved human amniotic membrane for surface reconstruction in severely damage rabbit corneas. Cornea, v.14, n.5, p.473-84, 1995.
- 11- LAUS, J.L.; ROSSI, M.A.; SOUZA, M.S.B.; BARROS, P.S.M.; MORALES, A. Avaliação dos efeitos de um novo adesivo para fins biológicos (Colagel) na ceratoplastia experimental em cães. Brazilian Journal of Veterinary Research and Animal Science, v.30, p.183-93, 1993. Supplement 1.

- 12- LEE, S.H.; TSENG, S.C.G. Amniotic membrane transplantation for persistent epithelial defects with ulceration. American Journal of Ophthalmology, v.123, n.3, p.303-12, 1997.
- 13- McLAUGHLIN, S.A.; BRIGHTMAN, A.H.; BROGDON, J.D.; HELPER, L.C.; REAM, V.; SZARJERSKI, M. Autogenous partial thickness corneal grafting in the dog. *In*: ANNUAL SCIENTIFIC PROGRAM OF THE AMERICAN COLLEGE OF VETERINARY OPHTHALMOLOGISTS, 14., 1983. Proceedings, p.135-53.
- 14- MORALES, A. Comparação entre enxertos autólogos livres e pediculados de conjuntiva no reparo de ceratectomias superficiais: estudo experimental em cães (Canis familiaris, Linnaeus, 1758). Jaboticabal, 1994. 77p. Dissertação -(Mestrado). Faculdade de Ciências Agrárias e Veterinárias, Universidade Estadual Paulista "Júlio de Mesquita Filho".
- PARSHALL, C.J. Lamellar corneal-scleral transposition. Journal of American Animal Hospital Association, v.9, n.4, p.270-7, 1973
- 16-PERUCCIO, C.; BOSIO, P.; CORNAGLIA, E. Indications and limits of cyanocrylate tissue adhesive in corneal ulcers and perforations. *In*: ANNUAL SCIENTIFIC PROGRAM OF THE AMERICAN COLLEGE OF VETERINARY OPHTHALMOLOGISTS, 15., 1984. Proceedings. p.147-56.
- 17- SCHOENAU, L.S.F.; PIPPI, N.L.; SCHOSSLER, J.E.V. Avaliação clínica preliminar do fechamento comparativo de incisões corneanas com sutura e Biofill (película celulósica). Ciência Rural, v.23, n.2, p.173-7, 1993.
- 18- STARTUP, F.G. Corneal ulceration in the dog. Journal of Small Animal Practice, v.25, n.12, p.737-52, 1984.
- 19- WHITLEY, R.D.; McLAUGHLIN, S.A.; SOUTHERLAND, E.M.; GILGER, B.C.; McRAE, E.E.; HAMOR, R. Surgical management of corneal ulcers and lacerations. *In*: AMERICAN SOCIETY OF VETERINARY OPHTHALMOLOGY AND INTERNATIONAL SOCIETY OF VETERINARY OPHTHALMOLOGY MEETING, 1990. Program., p.16-31.
- 20- WILKIE, D.A.; WOLF, E.D. Treatment of epibulbar melanocytoma in a dog using full-thickness eyewall resection and synthetic grafts. Journal of the American Veterinary Medical Association, v.198, n.6, p.1019-22, 1991.
- 21- WILSON, S.E.; BOURNE, W.N. Corneal preservation. Survey of Ophthalmology, v.33, n.4, p.237-59, 1989.

Recebido para publicação: 30/10/1998 Aprovado para publicação: 26/02/1999